
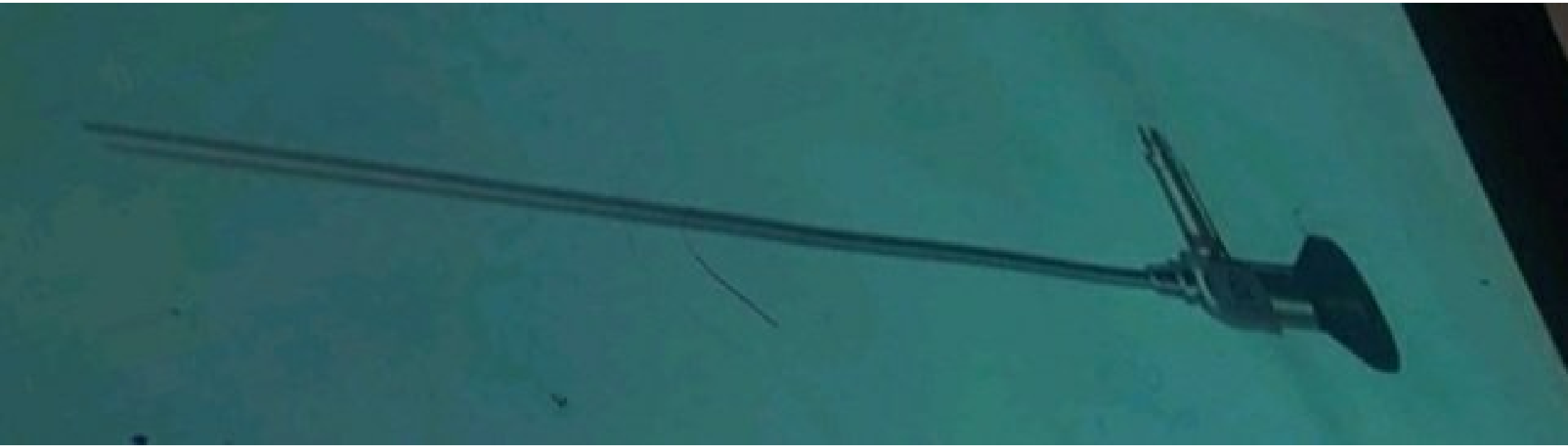

افيديو

A+P

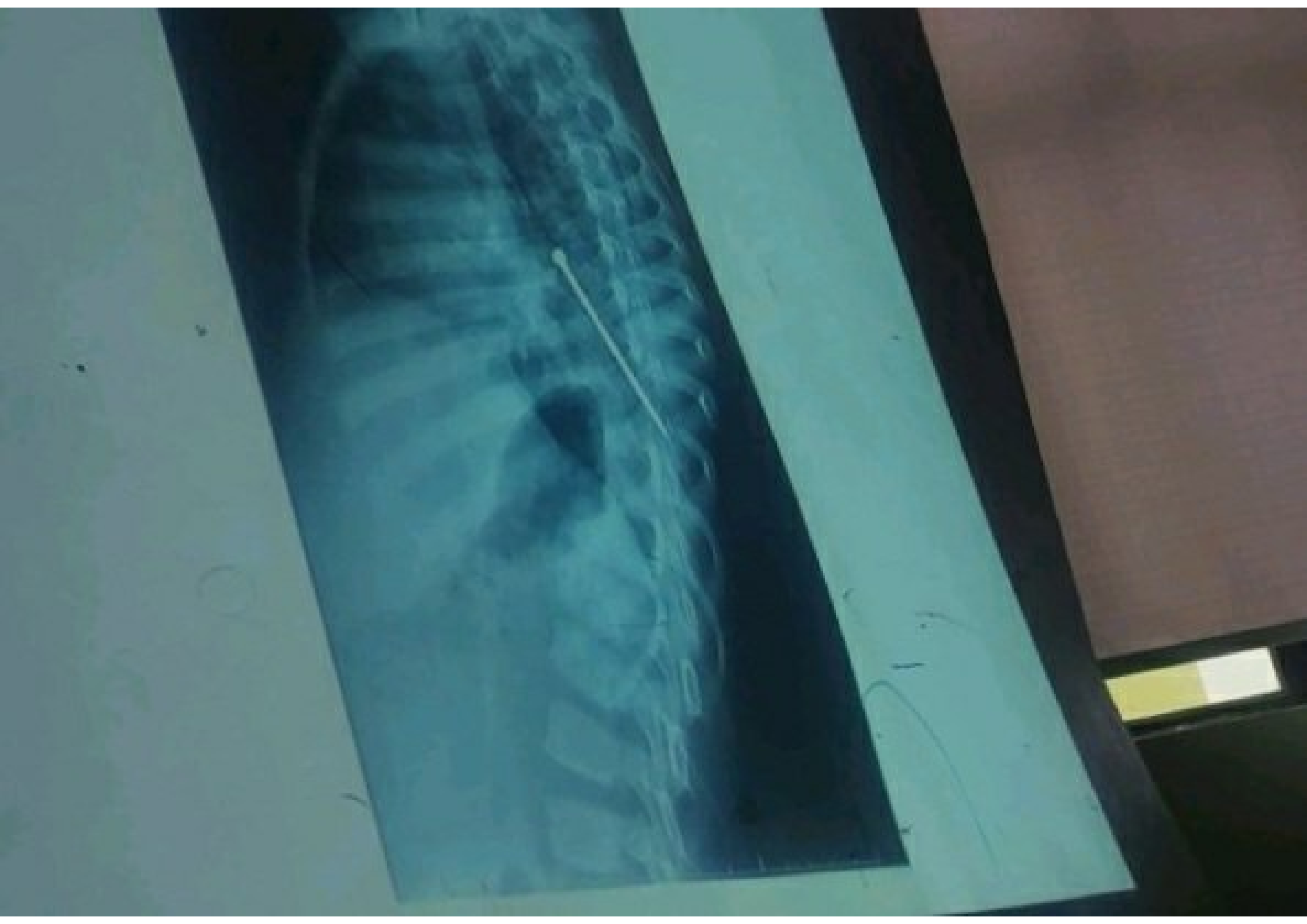

epiglottis

asty

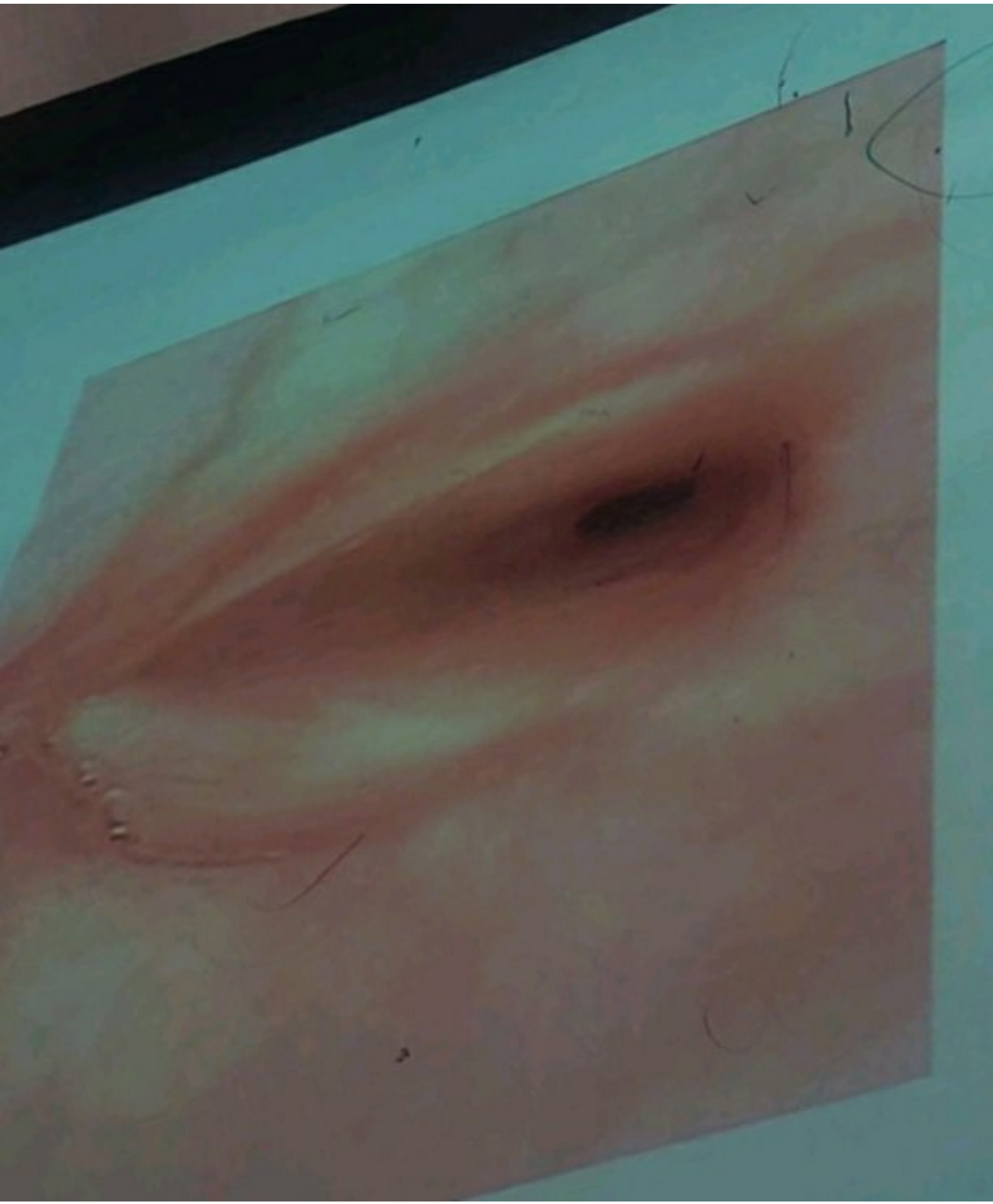

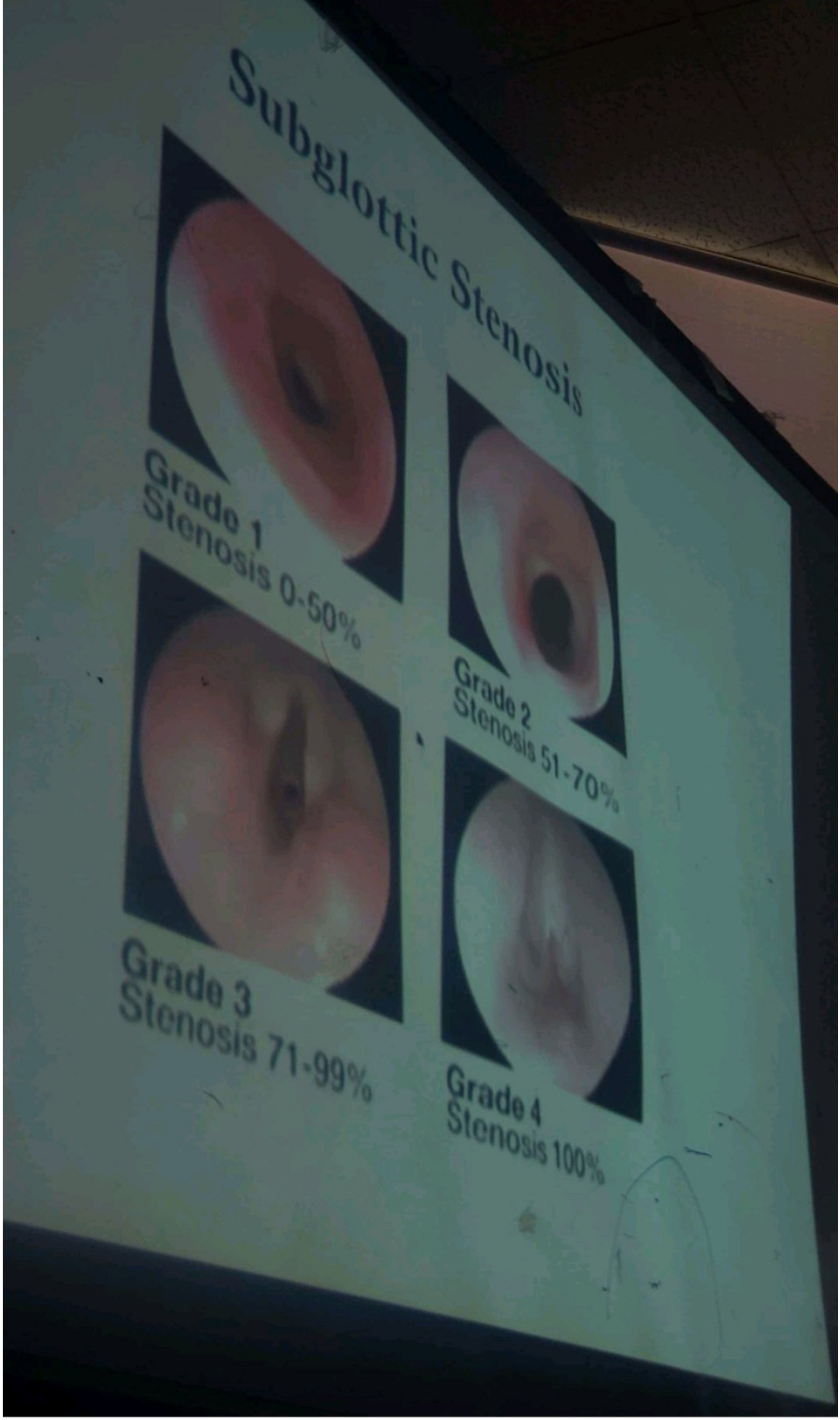
Subglottic Stenosis
Grade 1
Stenosis 0-50%
Grade 2
Stenosis 51-70%
Grade 3
Stenosis 71-99%
Grade 4
Stenosis 100%

CamScanner

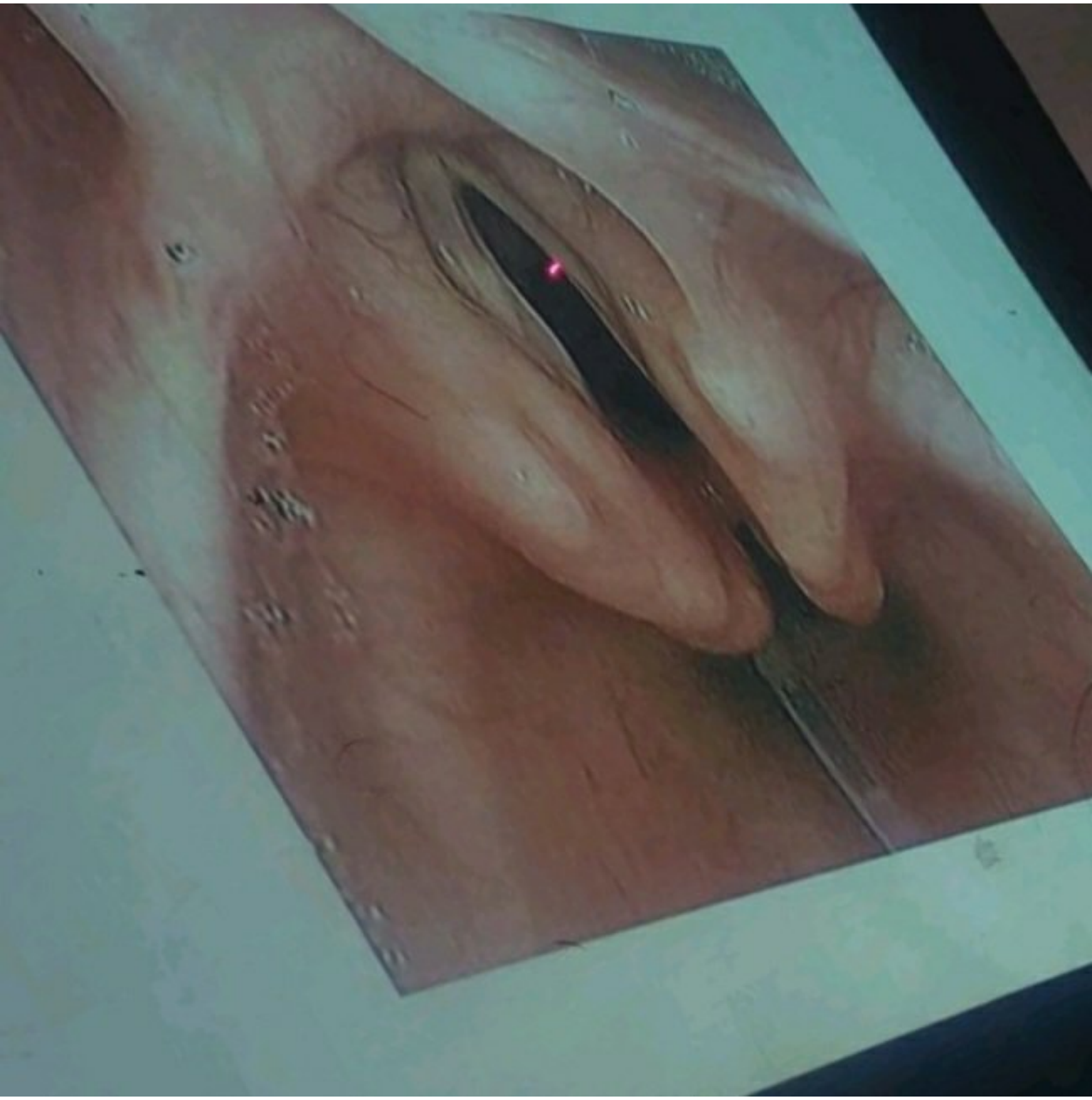

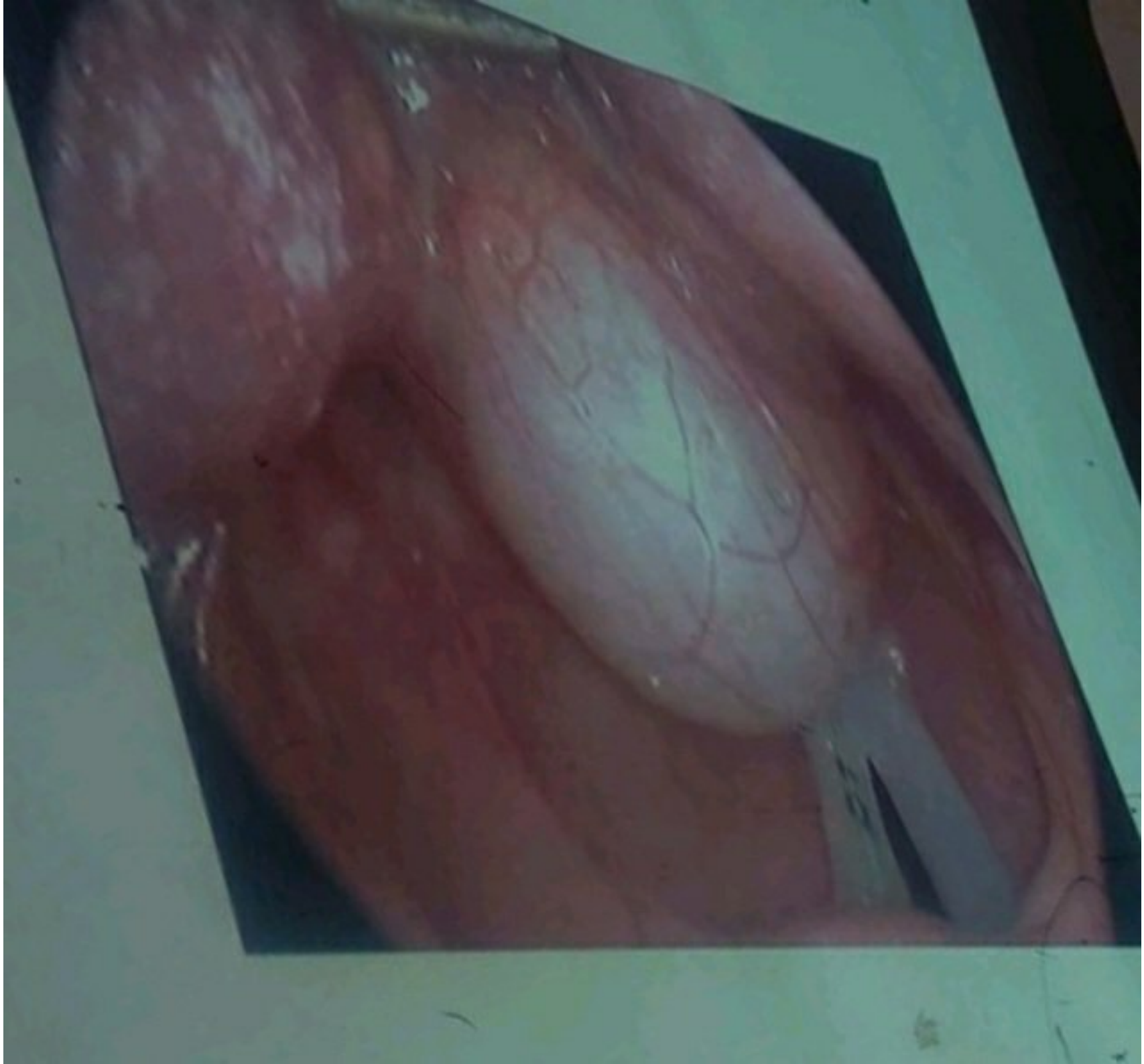

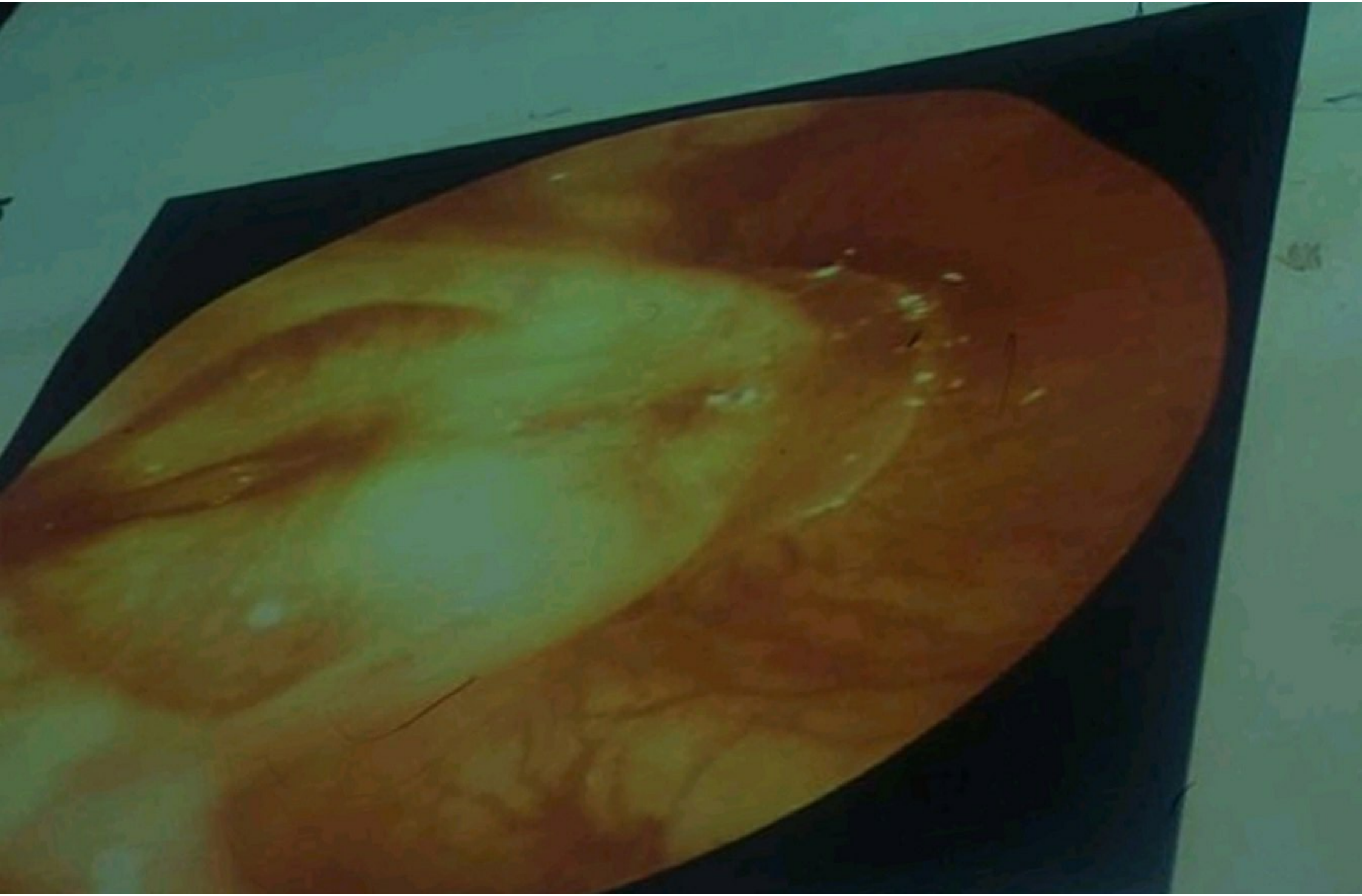

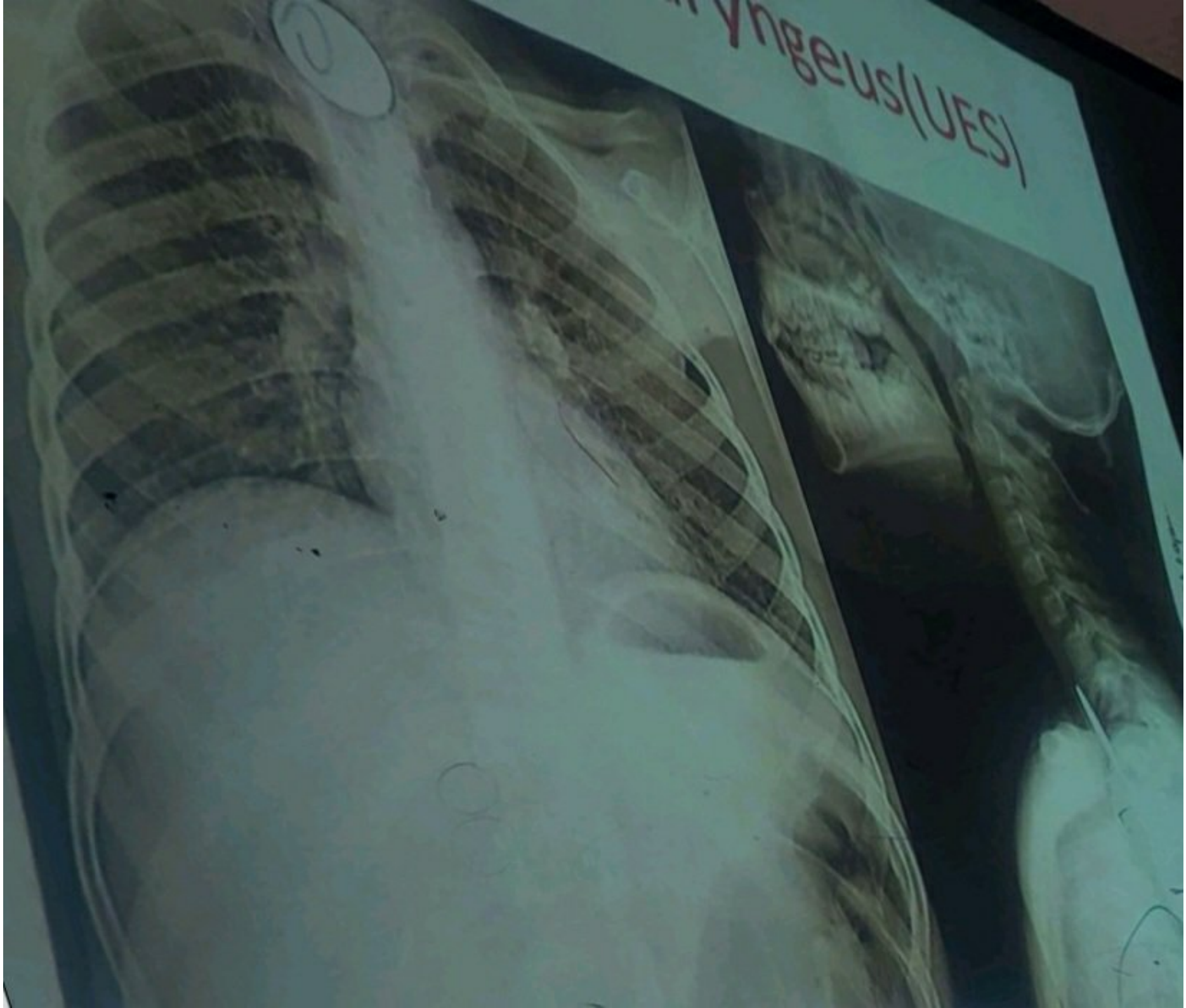
Pharyngeus(UES)

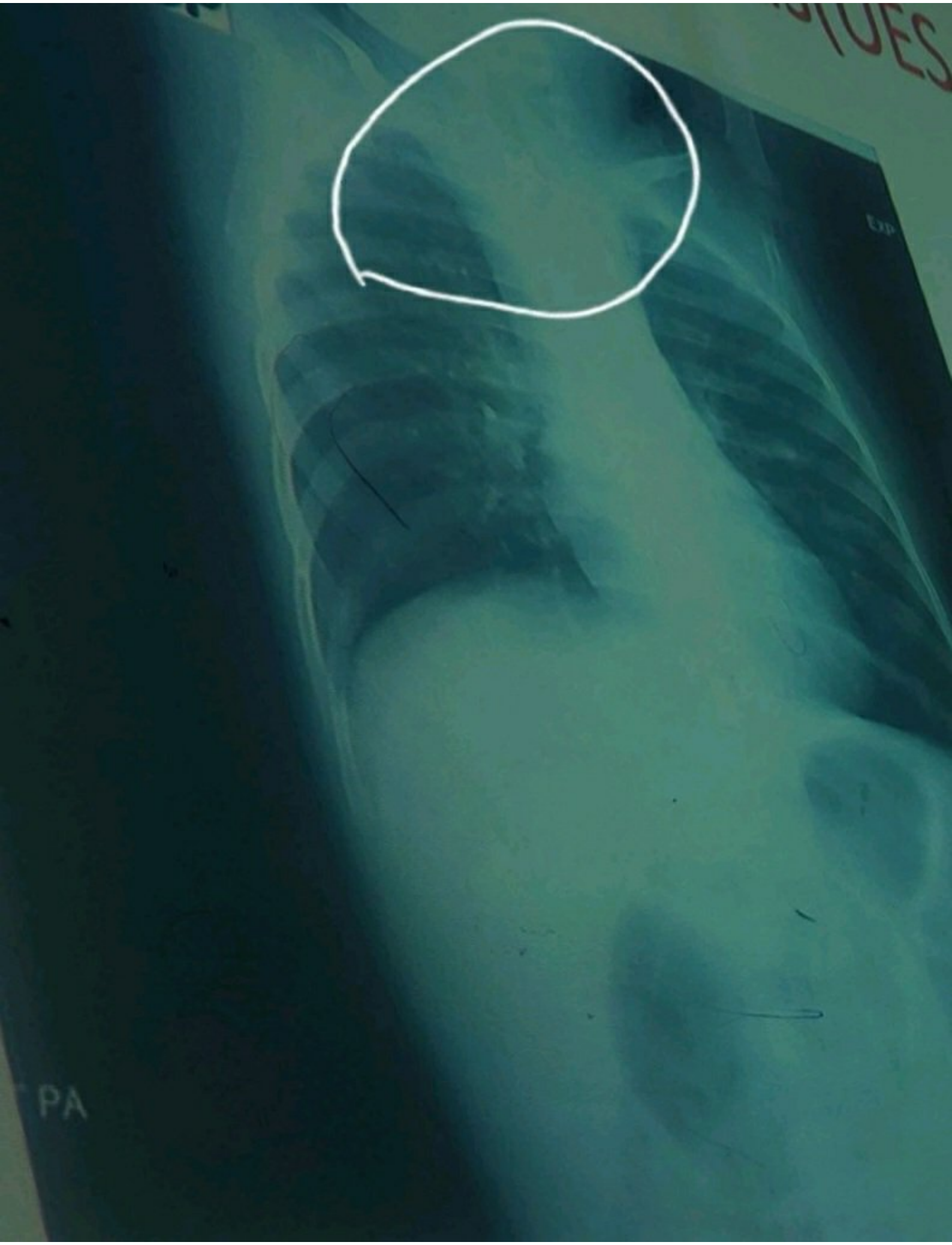
PA